

# First Clade Ib Monkeypox Virus Infection Reported in the Americas — California, November 2024

Vivian Levy, MD<sup>1,2</sup>; Anna Branzuela<sup>1</sup>; Kristina Hsieh, DrPH<sup>1</sup>; Shiffen Getabecha, MPH<sup>3</sup>; Ricardo Berumen III<sup>3</sup>; Kayla Saadeh, MPH<sup>3</sup>; Robert E. Snyder, PhD<sup>3</sup>; Gillian Marek, MD<sup>3</sup>; Daniel Dodson, MD<sup>3</sup>; Alyssa Newman, MS<sup>3</sup>; Jill K. Hacker, PhD<sup>3</sup>; Chantha Kath<sup>3</sup>; Faisal S. Minhaj, PharmD<sup>4</sup>; Crystal M. Gigante, PhD<sup>4</sup>; Shannon Gearhart, MD<sup>5</sup>; Alexander Kallen, MD<sup>6</sup>; Christina L. Hutson, PhD<sup>4</sup>; Kathleen Jacobson, MD<sup>3</sup>; Clade I Mpox Response Team.

# Abstract

A clade I monkeypox virus (MPXV) outbreak is ongoing in the Democratic Republic of the Congo; travel-associated clade I MPXV infections have been reported in non-African countries. In November 2024, San Mateo County Health in California identified an electronic laboratory report of polymerase chain reaction results suggestive of clade I MPXV infection in a male traveler who had recently returned from East Africa. After conferring with the California Department of Public Health (CDPH), a county health department worker visited the patient that same day at his home and obtained skin pustule swab specimens for expedited clade I MPXV testing. Clade I MPXV was confirmed the following day by the CDPH Viral and Rickettsial Disease Laboratory. This was the first reported clade I MPXV infection in the Americas. Among 83 identified contacts, five received JYNNEOS vaccine as postexposure prophylaxis. All contacts were monitored for 21 days; no secondary cases were identified. Patients with mpox-compatible lesions or clinical features should receive MPXV testing, and health care providers should immediately notify public health authorities of suspected clade I MPXV infections (e.g., mpox manifestations and travel history to an area with ongoing clade I MPXV transmission) or upon receiving a nonvariola orthopoxvirus DNA detected, clade II MPXV DNA undetectable test result to trigger additional testing and facilitate the rapid implementation of transmission-based precautions and other preventive public health interventions.

# Introduction

A clade I monkeypox virus (MPXV) outbreak in the Democratic Republic of the Congo (DRC) has been ongoing since 2023 amidst a worldwide outbreak of clade II MPXV that began in 2022. A newly emerged clade I subclade (clade Ib MPXV) has been spreading through close person-toperson contact in sub-Saharan African countries where MPXV is not endemic (1,2). Clade I MPXV infections have historically been associated with a higher case fatality rate (1.4%-11%)than have clade II MPXV infections (0.1%-3.6%) (3,4); however, recent estimates for clade Ia MPXV in patients who have received optimal supportive care were lower (1.4%-1.7%)(5), as were estimates for clade Ib MPXV in DRC and other east African countries where only clade Ib has been identified (<1%) (3,6). Isolated travel-associated clade Ib MPXV infections have also been reported outside of Africa; none have resulted in serious illness or death (7). In November 2024, a clade Ib MPXV case was identified in an otherwise healthy male patient in California. This report describes the clinical features of and public health response to the first identified clade Ib MPXV infection in the Americas.

## INSIDE

50 Notes from the Field: Seroprevalence of Highly Pathogenic Avian Influenza A(H5) Virus Infections Among Bovine Veterinary Practitioners — United States, September 2024

Continuing Education examination available at https://www.cdc.gov/mmwr/mmwr\_continuingEducation.html



U.S. DEPARTMENT OF HEALTH AND HUMAN SERVICES CENTERS FOR DISEASE CONTROL AND PREVENTION

# Methods

In November 2024, San Mateo (California) County (SMC) Health identified an electronic laboratory report (ELR) from a commercial laboratory with polymerase chain reaction (PCR) results suggestive of clade I MPXV infection (i.e., nonvariola orthopoxvirus [NVO] DNA detected, clade II MPXV DNA undetectable) via California's statewide ELR processing and case management systems, the Surveillance and Public Health Information Reporting and Exchange (SaPHIRE), and the California Reportable Disease Information Exchange. SMC Health alerted the California Department of Public Health (CDPH) Viral and Rickettsial Disease Laboratory (VRDL), that obtained PCR cycle threshold (Ct) results from the commercial laboratory, which supported the possible diagnosis of clade I MPXV. The same day, SMC Health visited and interviewed the patient to assess mpox risk factors, including travel history and clinical signs and symptoms; to collect additional lesion swabs for confirmatory clade I MPXV testing; and to guide any requisite public health activities in response to these findings. Clade I MPXV was confirmed by real-time PCR assays developed at VRDL, including a diagnostic triplex MPXV assay based on panMPXV, clade Ia MPXV, and clade II MPXV gene targets (8), and a newly developed surveillance assay (panMPXV, clade I, clade II, and panOrthopoxvirus targets) as well as clade Ib-specific PCR assay at CDC, and whole genome sequencing from both VRDL and CDC. This activity was reviewed by CDC, deemed not research, and was conducted consistent with applicable federal law and CDC policy.\* Written permission from the patient was obtained to share details of this case.

# **Investigation and Results**

### Case Investigation

Interviews with the traveler by medical providers and SMC Health revealed that before departure for Africa from the United States, he reported the presence of a small "ingrown hair" in the pubic area, which became more tender and swollen over the course of his 1-week trip in East Africa. He experienced subjective fever during his return to the United States via commercial airline (day 0) (Figure 1). On day 2 after returning to the United States, he was evaluated at two urgent care facilities for progressive signs and symptoms, including fever, shortness of breath, fatigue, and nausea, as well as new unilateral inguinal adenopathy. On exam, a 1 cm purulent, draining ulcer at the base of the penis was noted, with multiple shotty, tender left inguinal lymph nodes; no other rash or lesions were present. His travel history was not elicited during either of these urgent care evaluations. Results of diagnostic tests for other infectious diseases were negative, and he was prescribed oral trimethoprim-sulfamethoxazole and amoxicillin-clavulanic acid twice daily for presumed pubic folliculitis.

\* 45 C.E.R. part 46.102(l)(2), 21 C.F.R. part 56; 42 U.S.C. Sect. 241(d); 5 U.S.C. Sect. 552a; 44 U.S.C. Sect. 3501 et seq.

The MMWR series of publications is published by the Office of Science, U.S. Centers for Disease Control and Prevention (CDC), U.S. Department of Health and Human Services, Atlanta, GA 30329-4027.

Suggested citation: [Author names; first three, then et al., if more than six.] [Report title]. MMWR Morb Mortal Wkly Rep 2025;74:[inclusive page numbers].

### **U.S. Centers for Disease Control and Prevention**

Susan Monarez, PhD, Acting Director Debra Houry, MD, MPH, Chief Medical Officer and Deputy Director for Program and Science Samuel F. Posner, PhD, Director, Office of Science

#### MMWR Editorial and Production Staff (Weekly)

Michael Berkwits, MD, MSCE, Editor in Chief Rachel Gorwitz, MD, MPH, Acting Executive Editor Jacqueline Gindler, MD, Editor Paul Z. Siegel, MD, MPH, Associate Editor Mary Dott, MD, MPH, Online Editor Terisa F. Rutledge, Managing Editor Glenn Damon, Acting Lead Technical Writer-Editor Stacy Simon, MA, Morgan Thompson, Suzanne Webb, PhD, MA, Technical Writer-Editors Terraye M. Starr, Acting Lead Health Communication Specialist Alexander J. Gottardy, Maureen A. Leahy, Stephen R. Spriggs, Armina Velarde, Tong Yang Visual Information Specialists Quang M. Doan, MBA, Phyllis H. King, Moua Yang, Information Technology Specialists

#### MMWR Editorial Board

Timothy F. Jones, MD, Chairman

David W. Fleming, MD William E. Halperin, MD, DrPH, MPH Jewel Mullen, MD, MPH, MPA Jeff Niederdeppe, PhD Patricia Quinlisk, MD, MPH Kiana Cohen, MPH, Leslie Hamlin, Lowery Johnson, *Health Communication Specialists* Will Yang, MA, *Visual Information Specialist* 

Patrick L. Remington, MD, MPH Carlos Roig, MS, MA William Schaffner, MD Morgan Bobb Swanson, MD, PhD

Carolyn Brooks, ScD, MA Virginia A. Caine, MD Jonathan E. Fielding, MD, MPH, MBA

Matthew L. Boulton, MD, MPH

FIGURE 1. Signs and symptoms; clinical evaluation, findings, and management\*; and laboratory results in a case of clade lb monkeypox virus infection in a traveler to East Africa<sup>†</sup> — California, 2024

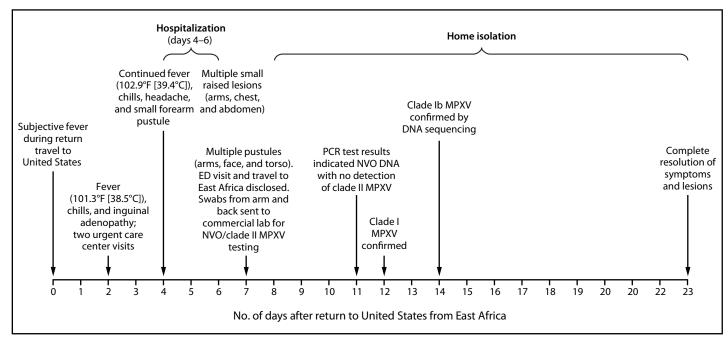

Abbreviations: ED = emergency department; MPXV = monkeypox virus; NVO = nonvariola orthopoxvirus; PCR = polymerase chain reaction.

\* Patient received oral antibiotics on two separate occasions, beginning on days 2–3, and again after hospital discharge on days 6–11. Intravenous antibiotics were administered during the patient's hospitalization.

<sup>+</sup> The patient's travel to East Africa was ascertained at the time of the ED evaluation on day 7. Swabs were sent for testing at that time.

Two days later (day 4), he was evaluated at an emergency department (ED) with persistent fever, chills, and headache. The pubic ulcer appeared to be healing, but lymphadenopathy was still present, as was a new small pustular lesion on his right forearm. Laboratory tests showed elevated erythrocyte sedimentation rate and elevated c-reactive protein that indicated inflammation and acutely elevated creatinine; he was hospitalized for presumed inguinal cellulitis that had not responded to oral antibiotics and acute kidney injury.

During administration of intravenous (IV) vancomycin in the ER, he experienced flushing and a nonpruritic rash on his right arm, symptoms that resolved when the infusion rate was decreased. IV broad-spectrum antibiotics were also empirically administered. Over the next few days, a pruritic rash described as "tiny bumps" appeared on his arms, chest, and abdomen; the rash was initially thought to be medication-related and reportedly improved following topical application of 2.5% hydrocortisone cream. On day 6, he was clinically improved, his fever had resolved, and his kidney function was normal. He was discharged on oral doxycycline and cefpodoxime.

The following day, the inguinal pain worsened, and discrete papular, vesicular, and pustular lesions appeared on his face, back, arms, and legs (Figure 2), prompting another ED visit. It was at this visit, 7 days after his return to the United States, that his travel to East Africa was first elicited. A mild leukocytosis was noted, and a computerized tomography scan demonstrated continued inguinal lymphadenopathy but excluded loculated fluid collections. The ulcer at the base of the penis was dry with mild surrounding induration and no drainage. Pustules on the patient's arm and back were swabbed and sent for varicella zoster virus (VZV) and MPXV testing.

On day 11, the commercial laboratory reported detection of NVO DNA (Ct = 25 [reactive]) and an absence of clade II MPXV DNA, suggesting possible clade I MPXV. VZV results were negative. Lesions from the patient's arm and leg were reswabbed on day 11 by SMC Health, and testing at CDPH VRDL the following morning revealed clade I MPXV DNA (diagnostic panMPXV positive but clade Ia and clade II negative; surveillance panMPXV/clade I MPXV/panOrthopoxvirus positive but clade II MPXV negative). On day 14, whole genome sequencing from the day 11-specimens conducted at CDPH VRDL and CDC confirmed clade Ib MPXV.<sup>†</sup>

The patient reported having attended social gatherings and received a full-body massage while traveling in East Africa, and he reported no sexual contact during travel. The patient isolated at home until all lesions resolved as verified by the local

<sup>&</sup>lt;sup>†</sup>https://www.ncbi.nlm.nih.gov/nuccore/PQ662929.1/

FIGURE 2. Progression of lesions in a patient with clade lb monkeypox virus infection 7, 11, and 23 days after return to the United States from East Africa — California, 2024

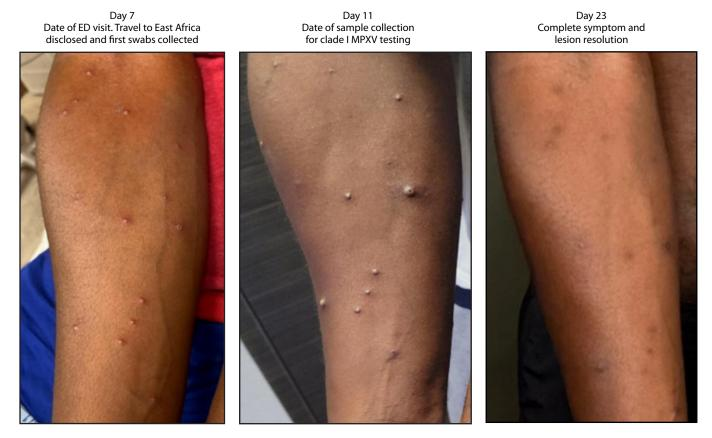

Photos/Anna Branzuela (photos reproduced with the patient's permission) Abbreviations: ED = emergency department; MPXV = monkeypox virus.

health department physician's clinical exam at the patient's home on day 23.

## **Identification of Contacts**

A total of 83 contacts were identified and stratified into the following risk groups<sup>§</sup> (9): one household contact (highrisk), four travel companions (uncertain or minimal risk), 10 flight contacts who were seated ≤6 feet of from the patient (uncertain or minimal risk), and 68 health care personnel (HCP) (three intermediate, 56 uncertain or minimal, and nine no identifiable risk). Most contacts (77) were enrolled in twice-daily automated symptom monitoring for 21 days; six flight contacts were unable to be reached. Six HCP reported incidental lesions on their necks, backs, or legs; these lesions were not characteristic of mpox, and no orthopoxvirus DNA was detected in swabs collected from these lesions. The household contact and four travel companions received JYNNEOS postexposure prophylaxis. No secondary cases were identified.

### **Public Health Response**

Before detection of this first clade I (i.e., clade Ib) MPXV infection in the Americas, CDC and public health partners had begun to adapt clade II MPXV surveillance efforts to support clade I MPXV preparedness. These included leveraging of commercial and public health laboratory testing as surveillance for clade I (i.e. NVO positive, clade II negative), implementation of additional laboratory-developed tests within public health laboratories and CDC (including the panMPXV and clade I MPXV PCR assays at CDPH VRDL), and the development and dissemination of public health and clinical guidance via CDC Health Action Network (HAN) and California Health Action Network (CAHAN) publications and dissemination of information to the laboratory community through CDC Laboratory Outreach Communication Systems (LOCS) messages. In addition, when the clade I MPXV outbreak in Africa was first recognized and reported internationally, CDPH created and implemented a statewide surveillance system to monitor ELR data daily for NVO/clade II MPXV PCR results that could be indicative of a clade I MPXV infection (i.e.,

<sup>§</sup>https://www.cdc.gov/mpox/php/monitoring/index.html

nonvariola orthopoxvirus DNA detected, clade II MPXV DNA undetectable). After identification of this clade Ib MPXV infection, public health interventions were quickly implemented, including continuing the ongoing daily monitoring for additional suspicious ELRs during contact tracing, clear and consistent communication and guidance through HAN and CAHAN reports, and ongoing additional communications with local health departments and clinicians since this first detection (*6*).

### Discussion

This case represents the first clade I MPXV (specifically, clade Ib) infection detected in the Americas. Consistent with other travel-associated clade Ib MPXV infections outside Africa, the infection did not result in severe illness, and the patient recovered without sequelae (7). In late November 2024, the Public Health Agency of Canada confirmed the first case of clade I MPXV in Manitoba (10). In January 2025, another travel-associated clade I mpox case in the United States was reported in Georgia; that patient's illness was also not severe, with no reported subsequent cases among contacts. In February 2025, two more travel-associated clade Ib mpox cases were reported, one each in New Hampshire and New York State; both patients are isolating and recovering at home. CDC and local public health partners continue to conduct clinical, epidemiological, laboratory, and wastewater surveillance that will enable rapid identification of, and response to, MPXV in the United States.

# Limitations

The findings in this report are subject to at least one limitation. Although it is assumed that the patient's infection was acquired in East Africa, and the "ingrown hair," present before the patient's departure from the United States was not characteristic of mpox, it was not tested for MPXV DNA. That lesion was the only reported symptom before his U.S. departure, and the remainder of the clinical course and timeline were consistent with exposure to and acquisition of MPXV infection in East Africa. Thus, although the break in skin might have served as a portal of entry, increasing the risk for MPXV infection while traveling, it is unlikely that this patient was infected with MPXV before travel to East Africa. This finding is also consistent with there being no other MPXV infections in SMC or in nearby counties within 21 days of onset of this patient's ulcer that were not already confirmed to have been attributed to clade IIb MPXV.

### Summary

What is already known about this topic?

A clade I monkeypox virus (MPXV) outbreak is ongoing in the Democratic Republic of the Congo. Travel-associated clade I MPXV infections have been reported in non-African countries.

#### What is added by this report?

The first reported clade lb MPXV infection in the Americas was identified via electronic laboratory reporting in California in a U.S. traveler who returned from East Africa. Rapid identification allowed for thorough contact tracing; no secondary cases were identified.

### What are the implications for public health practice?

Public health authorities should be notified immediately of suspected clade I MPXV infections (e.g., compatible symptoms and travel history, or compatible laboratory results [e.g., presence of nonvariola orthopoxvirus with no detection of clade II MPXV]) to trigger additional testing and enable rapid implementation of transmission-based precautions and other public health interventions.

# **Implications for Public Health Practice**

Given the possibility of future travel-associated clade I MPXV cases, public health partners should consider implementing electronic alert systems similar to that in California that scan ELR data for NVO-positive/clade II MPXV–negative results to identify suspected clade I MPXV infections. HCP should also promptly obtain a thorough travel history from all patients with an acute infection and consider mpox in persons with lesions or other clinical signs and symptoms compatible with mpox.<sup>¶</sup> HCP who see patients with clinical signs of mpox and who meet at least one of the epidemiologic criteria for clade I MPXV infection\*\* should immediately notify public health authorities to facilitate testing and the implementation of treatment and prevention interventions.

\*\* https://www.cdc.gov/mpox/hcp/case-definitions/index. html#cdc\_generic\_section\_5-epidemiologic-criteria

### Acknowledgments

Kismet Baldwin Santana, San Mateo County Health; Munya Mahiya, Wesley Yuen, San Mateo County Public Health Laboratory; Mahtab Shahkarami, California Department of Public Health; Jade Takakuwa, Kimberly Wilkins, CDC; Hayley Belles, Amber Erickson, Amanda Feldpausch, Jocelyn Love, Jessica Pavlick, Christina Sikes, Georgia Department of Public Health; Amanda Shinall, New York City Department of Health and Mental Hygiene; Benjamin Meana, Washington State Department of Health.

fhttps://www.cdc.gov/mpox/hcp/clinical-signs/index.html

#### **Clade I Mpox Response Team**

Robert Avina, California Department of Public Health; Josh Bunao, California Department of Public Health; Jahara Cayabyab, California Department of Public Health; Edwin Chojolan, California Department of Public Health; Erin Epson, California Department of Public Health; Alex Espinosa, California Department of Public Health; Bianca Gonzaga, California Department of Public Health; Monica Haw, California Department of Public Health; Kelly A. Johnson, California Department of Public Health; Awa Keinde, California Department of Public Health; Deidra Lemoine, California Department of Public Health; Kelsey Maccuish, California Department of Public Health; Alexia McGonagle, California Department of Public Health; Rilene Ng, California Department of Public Health; Rachel Piper, California Department of Public Health; Will Probert, California Department of Public Health; Maria Salas, California Department of Public Health; Brandon Stavig, California Department of Public Health; Juliet Stoltey, California Department of Public Health; Orlanda Tafolla, California Department of Public Health; Eric C. Tang, California Department of Public Health; Debra A. Wadford, California Department of Public Health; Jessica Watson, California Department of Public Health; Vivian Wong, California Department of Public Health; Ermias Belay, CDC; Shama Cash-Goldwasser, CDC; Whitni Davidson, CDC; Jiusheng Deng, CDC; Marie De Perio, CDC; Alida Gertz, CDC; David W. Hunter, CDC; Aaron Kofman, CDC; Ryan Lash, CDC; Andrea M. McCollum, CDC; A.D. McNaghten, CDC; Agam K. Rao, CDC; Panayampalli S. Satheshkumar, CDC; Emily Sims, CDC; Ian Williams, CDC; Italo Zecca, CDC.

Corresponding author: Kalya Saadeh, Kayla.saadeh@cdph.ca.gov.

All authors have completed and submitted the International Committee of Medical Journal Editors form for disclosure of potential conflicts of interest. No potential conflicts of interest were disclosed.

#### References

- World Health Organization. WHO Director-General declares mpox outbreak a public health emergency of international concern. Geneva, Switzerland: World Health Organization; 2024. https://www.who.int/ news/item/14-08-2024-who-director-general-declares-mpox-outbreaka-public-health-emergency-of-international-concern
- 2. African Centres for Disease Control and Prevention. Mpox dashboard. Addis Ababa, Ethiopia: African Centres for Disease Control and Prevention; 2024. Accessed December 9, 2024. https://dashboards. africacdc.org/
- Beiras CG, Malembi E, Escrig-Sarreta R, et al. Concurrent outbreaks of mpox in Africa—an update. Lancet 2025;405:86–96. PMID:39674184 https://doi.org/10.1016/S0140-6736(24)02353-5
- McQuiston JH, Luce R, Kazadi DM, et al.; CDC 2024 Clade I Mpox Response Team. U.S. preparedness and response to increasing clade I mpox cases in the Democratic Republic of the Congo—United States, 2024. MMWR Morb Mortal Wkly Rep 2024;73:435–40. PMID:38753567 https://doi.org/10.15585/mmwr.mm7319a3
- 5. National Institutes of Health. The antiviral tecovirimat is safe but did not improve clade I mpox resolution in Democratic Republic of the Congo. Bethesda, MD: US Department of Health and Human Services, National Institutes of Health; 2024. https://www.nih.gov/news-events/ news-releases/antiviral-tecovirimat-safe-did-not-improve-clade-i-mpoxresolution-democratic-republic-congo
- CDC. Emergency preparedness and response: first case of clade I mpox diagnosed in the United States. Atlanta, GA: US Department of Health and Human Services, CDC; 2024. https://www.cdc.gov/han/2024/ han00519.html
- CDC. Mpox: mpox in the United States and around the world: current situation. Atlanta, GA: US Department of Health and Human Services, CDC; 2024. https://www.cdc.gov/mpox/situation-summary/index.html
- Li Y, Zhao H, Wilkins K, Hughes C, Damon IK. Real-time PCR assays for the specific detection of monkeypox virus West African and Congo Basin strain DNA. J Virol Methods 2010;169:223–7. PMID:20643162 https://doi.org/10.1016/j.jviromet.2010.07.012
- CDC. Mpox. Mpox infection prevention and control in healthcare settings. Atlanta, GA: US Department of Health and Human Services, CDC; 2024. https://www.cdc.gov/mpox/hcp/infection-control/ healthcare-settings.html
- Public Health Agency of Canada. Public Health Agency of Canada confirms the first case of clade I mpox in Canada. Ottawa, Ontario: Public Health Agency of Canada; 2024. https://www.canada.ca/en/public-health/ news/2024/11/public-health-agency-of-canada-confirms-the-first-caseof-clade-i-mpox-in-canada.html

<sup>&</sup>lt;sup>1</sup>San Mateo County Health, San Mateo, California; <sup>2</sup>Division of Infectious Diseases and Geographic Medicine, Stanford University, Stanford, California; <sup>3</sup>California Department of Public Health; <sup>4</sup>Division of High Consequence Pathogens and Pathology, National Center for Emerging and Zoonotic Infectious Diseases, CDC; <sup>5</sup>Division of Global Migration Health, National Center for Emerging and Zoonotic Infectious Diseases, CDC; <sup>6</sup>Division of Healthcare Quality and Promotion, National Center for Emerging and Zoonotic Infectious Diseases, CDC.

# Notes from the Field

# Seroprevalence of Highly Pathogenic Avian Influenza A(H5) Virus Infections Among Bovine Veterinary Practitioners — United States, September 2024

Jerome Leonard<sup>1,2</sup>; Elizabeth J. Harker<sup>1</sup>; Christine M. Szablewski<sup>1</sup>; Sara F. Margrey<sup>3</sup>; K. Fred Gingrich II<sup>4</sup>; Keyana Crossley<sup>5</sup>; Emily Fletcher<sup>3</sup>; Claire J. McCreavy<sup>1</sup>; Sabrina Weis-Torres<sup>6</sup>; Dennis Wang<sup>2,7</sup>; Emma K. Noble<sup>1</sup>; Min Z. Levine<sup>1</sup>; H. Pamela Pagano<sup>1</sup>; Crystal Holiday<sup>1</sup>; Feng Liu<sup>1</sup>; Stacie Jefferson<sup>1</sup>; Zhu-Nan Li<sup>1</sup>; F. Liaini Gross<sup>1</sup>; Carrie Reed<sup>1</sup>; Sascha Ellington<sup>1</sup>; Alexandra M. Mellis<sup>1</sup>; Samantha M. Olson<sup>1</sup>

The current outbreak of highly pathogenic avian influenza (HPAI) A(H5) clade 2.3.4.4.b viruses, genotype B3.13, among dairy cattle was first detected in March 2024 (1), with human cases of HPAI A(H5) among dairy farm workers identified beginning in April (2). Farm workers and bovine veterinary practitioners working with HPAI A(H5) virus–infected cattle are at increased risk for HPAI A(H5) exposure; in the current outbreak, most human infections with HPAI A(H5) have been mild and were detected through enhanced surveillance of persons working with affected animals (2).

# **Investigation and Outcomes**

To investigate the prevalence of recent HPAI A(H5) infection among U.S. bovine veterinary practitioners, CDC conducted an HPAI A(H5) serosurvey (September 12-13, 2024) with a target enrollment of 150 bovine veterinary practitioners with cattle exposure in the previous 3 months and assessed their exposures since January 2024. Practitioners were recruited in-person at an annual veterinary conference and through emails to conference attendees. Participation was anonymous, and participants received a \$50 USD gift card as compensation after the blood draw. At the time of this serosurvey, HPAI A(H5) in dairy cattle had been detected in 14 U.S. states, with four human cases in persons with dairy cattle exposure in three states.\* This serosurvey was reviewed and approved by the Ohio Department of Health institutional review board and was conducted consistent with applicable federal law and CDC policy.<sup>†</sup>

All 150 surveyed practitioners were serologically tested for antibodies to recent HPAI A(H5) virus infection (3). Participants reported their primary practice in 46 U.S. states (143) and Canada (seven). Among all survey participants, 82 (55%) practiced in states with HPAI A(H5) virus–positive dairy herds, and 25 (17%) worked with dairy cattle with known or suspected HPAI A(H5) infection.<sup>§</sup>

Three (2%; 95% CI = 0.7%–5.7%) survey participants had antibodies to HPAI A(H5)<sup>¶</sup> suggestive of recent HPAI A(H5) infection; all were U.S.-based practitioners. None of the practitioners with positive serology results reported respiratory or influenza-like symptoms, including conjunctivitis<sup>\*\*</sup> nor had any received testing for influenza since January 2024.

All three practitioners with positive serology results provided care to multiple animals,<sup>††</sup> including dairy cattle; two also provided care to nondairy cattle, one provided care to poultry, and one worked at livestock markets. None worked with dairy cattle with known or suspected HPAI A(H5) virus infection; however, one practitioner did work with HPAI A(H5) viruspositive poultry. Two of the participants with a positive serologic test result reported practicing in multiple U.S. states, and two practiced in states with known HPAI A(H5) infection among cattle (Figure). However, one reported providing veterinary care to dairy cattle only in Georgia and to nondairy cattle in South Carolina; these states had not previously reported HPAI A(H5) infection in dairy cattle (1). All reported wearing gloves or a clothing cover when providing veterinary care to cattle (including a variety of clinical activities, such as pregnancy checking or surgery)<sup>§§</sup>; none reported wearing respiratory or eye protection.

<sup>\*</sup> As of September 13, a total of 14 cases of HPAI A(H5) virus infection in humans had been detected, four of whom had exposure to dairy cattle, nine to poultry, and one to an unidentified source. States with reported dairy herd infections of HPAI A(H5) as of September 2024 include the following 14 states: California, Colorado, Idaho, Iowa, Kansas, Michigan, Minnesota, New Mexico, North Carolina, Ohio, Oklahoma, South Dakota, Texas, and Wyoming. States with reported human HPAI A(H5) virus infections with dairy cattle exposures (as of September 2024) include Colorado, Michigan, and Texas.

<sup>&</sup>lt;sup>†</sup> 45 C.F.R. part 46.102(l)(2), 21 C.F.R. part 56; 42 U.S.C. Sect. 241(d); 5 U.S.C. Sect. 552a; 44 U.S.C. Sect. 3501 et seq.

<sup>§</sup> Suspected infection for cattle and poultry was defined as having clinical suspicion or signs or symptoms of HPAI A(H5) virus infection without confirmatory testing.

<sup>9</sup> A positive serologic test result is defined as antibody titers ≥40 by the microneutralization assay and titers ≥40 by the hemagglutinin inhibition assay against a wild type influenza A(H5N1) 2.3.4.4b A virus. https://www.who. int/teams/global-influenza-programme/avian-influenza/case-definitions

<sup>\*\*</sup> Practitioners were asked, "Have you had any respiratory or flu-like symptoms since January 2024?" Those who responded affirmatively were asked about specific symptoms including fever; feverishness or chills; cough; fatigue; sore throat; runny or stuffy nose; sneezing; nausea or vomiting; diarrhea; headache; rash; muscle or body aches; red, draining, or itching eyes (and specifically conjunctivitis); difficulty breathing or shortness of breath; and seizures.

<sup>&</sup>lt;sup>††</sup> Practitioners with evidence of HPAI A(H5) virus infection also reported exposure to goats or sheep (three), swine (two), and cats (three). One practitioner reported providing veterinary care to another (unspecified) animal not listed in the survey (i.e., not dairy cattle; other cattle; swine, pigs, or hogs; alpacas or llamas; poultry; wild birds including wild waterfowl; goats or sheep; or cats).

<sup>&</sup>lt;sup>§§</sup> Practitioners reported the following activities when working with dairy cattle: intervening during calving or maternity care (two); surgery (two); mammary exam or treatment administration (one); feeding (two); drenching, tubing, or administering oral medications (one); administering vaccines or injectable medications including intravenous fluids (two); podiatry (one); pregnancy checking (three); and postmortem examinations or necropsies (two). Use of personal protective equipment varied based on the clinical activity.

FIGURE. States with serosurvey-enrolled bovine veterinary practitioners\* and states reporting highly pathogenic avian influenza A(H5) infections in dairy cattle — United States, September 2024

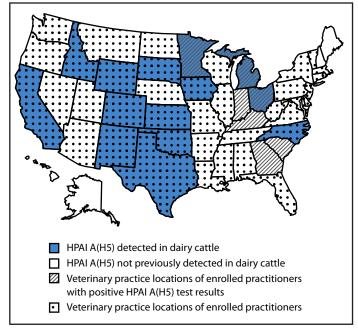

Abbreviation: HPAI = highly pathogenic avian influenza.

\* Two practitioners with a positive serologic HPAI A(H5) test result indicating recent infection practiced in multiple states.

# **Preliminary Conclusions and Actions**

Among 150 bovine veterinary practitioners, three had evidence of recent infection with HPAI A(H5) virus, including one who only practiced in two states (Georgia and South Carolina) with no known HPAI A(H5) virus infection in cattle and no reported human cases (1,2); this practitioner reported no exposures to animals with known or suspected HPAI A(H5) virus infections. These findings suggest that there might be HPAI A(H5) virus—infected dairy cattle in states where infection in dairy cattle has not yet been identified, highlighting the importance of rapid identification of infected dairy cattle through herd and bulk milk testing as recently announced by the U.S. Department of Agriculture.

No practitioners with positive HPAI A(H5) serology results in this study reported influenza-like symptoms, including conjunctivitis. Detection of HPAI A(H5) antibodies in persons without reported symptoms suggests that surveillance of symptomatic exposed workers might underestimate human infection. CDC recently recommended offering the influenza antiviral oseltamivir as postexposure prophylaxis or treatment and HPAI A(H5) molecular testing to asymptomatic workers

### Summary

#### What is already known about this topic?

Highly pathogenic avian influenza (HPAI) A(H5) virus infections have been detected in humans exposed to infected dairy cattle.

## What is added by this report?

Public health officials conducted a serosurvey among 150 bovine veterinary practitioners. Three practitioners had evidence of recent infection with HPAI A(H5) virus, including two without exposures to animals with known or suspected HPAI A(H5) virus infections and one who did not practice in a U.S. state with known HPAI A(H5) virus–infected cattle.

### What are the implications for public health practice?

These findings suggest the possible benefit of systematic surveillance for rapid identification of HPAI A(H5) virus in dairy cattle, milk, and humans who are exposed to cattle to ensure appropriate hazard assessments.

with high exposure\*\*\* to infected animals (4). Continued efforts to disseminate these guidelines are important for persons with exposure to dairy cattle, including bovine veterinary practitioners.

No seropositive practitioner knew that they were working with dairy cattle with known or suspected HPAI A(H5) infection. None of the seropositive practitioners reported wearing respiratory or eye protection while providing veterinary care to cattle. Neither respiratory or eye protection is recommended when working with uninfected animals in regions without confirmed cases; however, safety goggles and a respirator are recommended when working with uninfected animals in regions where there are confirmed or potentially infected animals (4). HPAI A(H5) virus is known to be present in high concentrations in milk produced by infected cattle, introducing infection risk through respiratory, ocular, and gastrointestinal exposure (5). Continued systematic surveillance of livestock and milk could aid in appropriate occupational hazard assessment.<sup>†††</sup>

Since the time that this serosurvey was conducted, the HPAI A(H5) outbreak has expanded to include 67 confirmed human cases, including 40 with dairy cattle exposure (1,2). These data highlight the possible benefit of national seroprevalence assessments of recent HPAI A(H5) infection among practitioners at increased risk for exposure, which might help assess occupational risk in states without confirmed HPAI A(H5) virus detections in dairy cattle.

<sup>\*\*\*</sup> Defined as contact with living or dead animals with confirmed or potential HPAI A(H5) infection (e.g., poultry culling operations or work in sick pens) or contact with raw milk, other secretions, udders, or viscera from a farm with confirmed or potentially infected animals (e.g., work in a milking parlor, raw milk processing, and some slaughterhouse work).

<sup>&</sup>lt;sup>†††</sup> https://www.aphis.usda.gov/sites/default/files/20241205-federal-order-final.pdf

<sup>55</sup> https://www.aphis.usda.gov/news/agency-announcements/ usda-builds-actions-protect-livestock-public-health-h5n1-avian-influenza

#### Acknowledgments

Andrew Bowman, Hannah Cochran, Madison Owsiany, Lauren Smith, Natalie Tarbuck, Ohio State University; Marlana Brown, CDC; Richard Gary, Ohio Department of Health; the American Association of Bovine Practitioners; the bovine veterinary practitioners who participated in this serosurvey.

Corresponding author: Samantha M. Olson, ylz8@cdc.gov.

All authors have completed and submitted the International Committee of Medical Journal Editors form for disclosure of potential conflicts of interest. Samantha M. Olson reports receipt of travel support from the Gates Foundation. K. Fred Gingrich II reports assistance from the American Association of Bovine Practitioners (AABP) in locating study participants and receipt of discounted booth space in the AABP exhibit hall to conduct the study. No other potential conflicts of interest were disclosed.

#### References

- Animal and Plant Health Inspection Service, US Department of Agriculture. Detections of highly pathogenic avian influenza. Riverdale, MD: US Department of Agriculture, Animal and Plant Health Inspection Service; 2024. Accessed December 5, 2024. https://www.aphis.usda.gov/ livestock-poultry-disease/avian/avian-influenza/hpai-detections
- CDC. H5 bird flu: current situation. Atlanta, GA: US Department of Health and Human Services, CDC; 2024. Accessed December 12, 2024. https://www.cdc.gov/bird-flu/situation-summary/index.html
- Mellis AM, Coyle J, Marshall KE, et al. Serologic evidence of recent infection with highly pathogenic avian influenza A(H5) virus among dairy workers—Michigan and Colorado, June–August 2024. MMWR Morb Mortal Wkly Rep 2024;73:1004–9. PMID:39509348 https://doi. org/10.15585/mmwr.mm7344a3
- 4. CDC. Avian influenza (bird flu). Interim guidance for employers to reduce the risk of novel influenza A for people working with or exposed to animals. Atlanta, GA: US Department of Health and Human Services, CDC; 2024. Accessed December 2, 2024. https://www.cdc.gov/bird-flu/ prevention/worker-protection-ppe.html
- Halwe NJ, Cool K, Breithaupt A, et al. H5N1 clade 2.3.4.4b dynamics in experimentally infected calves and cows. Nature 2024. Epub September 25, 2024. PMID:39321846 https://doi.org/10.1038/s41586-024-08063-y

<sup>&</sup>lt;sup>1</sup>Influenza Division, National Center for Immunization and Respiratory Diseases, CDC; <sup>2</sup>Epidemic Intelligence Service, CDC; <sup>3</sup>Ohio Department of Health; <sup>4</sup>American Association of Bovine Practitioners, Ashland, Ohio; <sup>5</sup>Office of Safety, Security, and Asset Management, CDC; <sup>6</sup>Division of Viral Hepatitis, National Center for HIV, Viral Hepatitis, STD, and Tuberculosis Prevention, CDC; <sup>7</sup>Coronavirus and Other Respiratory Viruses Division, National Center for Immunization and Respiratory Diseases, CDC.

The *Morbidity and Mortality Weekly Report (MMWR)* Series is prepared by the U.S. Centers for Disease Control and Prevention (CDC) and is available free of charge in electronic format. To receive an electronic copy each week, visit *MMWR* at *https://www.cdc.gov/mmwr/index.html*.

Readers who have difficulty accessing this PDF file may access the HTML file at https://www.cdc.gov/mmwr/index2025.html. Address all inquiries about the *MMWR* Series to Editor-in-Chief, *MMWR* Series, Mailstop V25-5, CDC, 1600 Clifton Rd., N.E., Atlanta, GA 30329-4027 or to mmwrq@cdc.gov.

All material in the MMWR Series is in the public domain and may be used and reprinted without permission; citation as to source, however, is appreciated.

MMWR and Morbidity and Mortality Weekly Report are service marks of the U.S. Department of Health and Human Services.

Use of trade names and commercial sources is for identification only and does not imply endorsement by the U.S. Department of Health and Human Services.

References to non-CDC sites on the Internet are provided as a service to *MMWR* readers and do not constitute or imply endorsement of these organizations or their programs by CDC or the U.S. Department of Health and Human Services. CDC is not responsible for the content of these sites. URL addresses listed in *MMWR* were current as of the date of publication.

ISSN: 0149-2195 (Print)